



SAW THE WAY FOUNDATION.

PATIENT REGISTRATIN FORM FOR MEDICAL ASSISTANCE.

DATE:05-11-2025

PATIENT DETAILS:

PATIENT'S NAME : ARPITA YADAV

AGE: 08 years

GENDER FEMALE

FATHER'S NAME: Mr. KUNJBIHARI

OCCUPATION: LABOUR

FAMILY INCOME: NA

PATIENT SUFFERING FROM :RETINOBLASTOMA (EYE CANCER)

TREATMENTIS DONE AT :Aaims Hospital, New Delhi



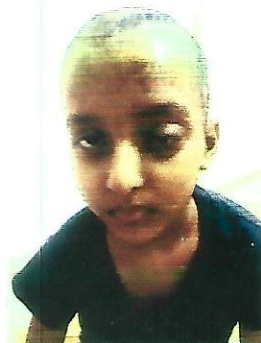

PATIENT SUMMARY:

Arptia is suffering with life threatening disease of Eye Cancer and her treatment is going on AIIMS Hospital. Arpita's father is currently working as labour and he is not able to fulfill his family's need. They are in very miserable situation currently, kindly help child for his chemotherapy and surgery treatment in which financial assistance required is 2,00,000/-.

DECLARATION:

I HEREBY DECLARE THAT THE INFORMATION GIVEN ABOVE IS TRUE AND TO THE BEST OF MY KNOWLEDGE.I AM NOT IN THE FINANCIAL POSTION TO ARRANGE FUNDS REQUIRED FOR THE TREATMENT OF MY CHILD.I AM FULLY AWARE OF THE FACT THE ORGANISATION WILL BE RAISING FUND FOR THE TREATMENT OF MY CHILD AND I HAVE NO OBJECTION WITH IT.

(SIGN OF THE FATHER/GUARDIAN)

सौभाग्य में -

श्रीमान महीश्वर -

सौ द्रव्य पाठन

महीश्वर -

सावित्री विवेक है कि मैंने कभी भी नाम -

आपका नाम है यह अभी उस ही वक्त की है

जिसका उद्घाटन संस्था द्वारा वक्त में चला रहा है

मैंने कभी भी ऐसी वक्त उद्घाटन है

आम उद्घाटन वक्त पर है, पर वक्त में उसका उद्घाटन चल रहा है।

RP सेक्टर में I.N.C. होनी है जिसका उद्घाटन

द्वारा मैं 2 वक्त उद्घाटन कर रहा हूँ।

जिस वक्त सौ द्रव्य पाठन संस्था द्वारा हमारी

मदद हो रही है मैं इस संस्था की धन्यवाद

धन्यवाद

कुमारविहारी

ग्राम बड़वाड़ा जिला

जी. देवरी (उ.प्र.)



DEPARTMENT OF RADIODIAGNOSIS & INTERVENTIONAL RADIOLOGY
ALL INDIA INSTITUTE OF MEDICAL SCIENCES (AIIMS)
NEW DELHI

Patient Name: ARPITA YADAV
UHID: 108079380
OPD / Ward: Paediatrics
Procedure: MRI SCAN Main

Gender/Age: F/8 y
Exam Date: 06/09/2025 12.44PM
Modality: MR
Room: 18

MRI: BRAIN

Clinical details: case of intracranial GCT in sellar/suprasellar region status post op(march 2025) and post 4 cycles of chemotherapy (last on 04.08.2025)

IMAGING PARAMETERS

Axial: FLAIR, T1 & T2, DWI, SWI, T1PG
Sagittal: T2, T1PG 3D, Coronal: T2

Findings:

- T2/T1 hypointense cavity seen in the suprasellar region showing no diffusion restriction, or enhancing foci, measuring ~ 11 x 13.7 mm in size. Blooming foci seen in the cavity on GRE images which appear hyperintense on the phase images - likely hemosiderin staining
- Dural thickening and enhancement seen along the anterior left frontal lobe, bilateral temporal lobe
- Note made on the omaya reservoir at the right lateral parietal region with CSF catheter tip in the frontal horn of the right lateral ventricle
- Few T2/FLAIR hyperintense foci in the left centrum semiovale - non specific
- No evidence of hydrocephalus seen

Both the cerebral hemispheres show normal MR morphology, signal intensity and gray-white matter differentiation.

Both lateral ventricles and third ventricle is normal in size.

Brain stem and cerebellar hemispheres are showing normal MR morphology, signal intensity and outline.

Fourth ventricle is normal in size and midline in position.

Basal cisterns are normally visualized.

No midline shift is seen.

Sella is normal in size. Pituitary gland is visualized normally with both anterior & posterior lobes showing normal signal intensity.

IMPRESSION:

In a k/c/o intracranial suprasellar GCT, post op and post chemotherapy, current scan shows

Post op cavity in the suprasellar region with no focal enhancement

Enhancing Dural thickening along the left frontal and bilateral temporal lobe -?dural spread of the disease

Please discuss in RC.



सर्वेभ्यो नमो

एकक/Unit
विभाग/Dept.

अ० भा० आ० सं० अस्पताल/A.I.I.M.S. HOSPITAL बहिरंग रोगी विभाग /Out Patient Department

अस्पताल के अन्दर धूम्रपान मना है।/SMOKING IS PROHIBITED IN HOSPITAL PREMISES



(7)

OPR-6

नाक कान गला विभाग
UHID:108079380
ABHA: 91-4517-2076-8345
arpitayadav_70707@abdm
Dept No: 20250090002979

कमरा / Room
A-628
Queue / संख्या
F12
Unit-I, ENT,

न सं/O.P.D. Regn. No.

अर्पिता यादव / ARPITA YADAV

D/O KUNJ BIHARI
8Y 4M 8D / F(महिला)
BAREPAR, PANDAV, DEORIA, UTTAR
PRADESH, INDIA
Ph: 8004561742 General Rs. 0
Follow Up Patient

मंगल, शुक्र



Reporting: 08:35 47
09/05/2025

पता/Address

निदान/Diagnosis

दिनांक/Date

उपचार/Treatment

Gr : PTA → (N) theadisy sens. bivity

R. Yuf

नाक कान गला विभाग
UHID:108079380
ABHA: 91-4517-2076-8345
arpitayadav_7201701@abdm
Dept No: 20250090002979

कमरा / Room
A-628
Queue / संख्या
F20
Unit-I, ENT,

अर्पिता यादव / ARPITA YADAV

D/O KUNJ BIHARI
8Y 9M 18D / F(महिला)
BAREPAR, PANDAV, DEORIA, UTTAR
PRADESH INDIA
Ph: 8004561742 General Rs. 0
Follow Up Patient

मंगल, शुक्र



Reporting: 08:38:08
17/10/2025

UP - (N) der punt 3 reg
UPPTI (+)

Gr

(N)

(N)



CLEAN AND GREEN AIIMS / एम्स का बही संकल्प, स्वच्छता से काया कल्प

अंगदान-जीवन का बहुमूल्य उपहार / ORGAN DONATION - A GIFT OF LIFE





प्रयोगशाला चिकित्सा विभाग
Department of Laboratory Medicine
अखिल भारतीय आयुर्विज्ञान संस्थान, नई दिल्ली
All India Institute of Medical Sciences, New Delhi



UID:	108079380	Sex:	Female
Patient Name:	Miss. ARPITA YADAV	Sample Received Date:	18-Oct-2025 11:19 PM
Age:	8Y 9m	Department:	ENT
Reg Date:	18-Oct-2025 13:19:11M	Sample Collection Date:	18-Oct-2025 08:13 AM
Recommended By:		Sample Details:	11181025-0018
Lab Sub Centre:	SMART Lab, New RAK OPD	Lab Reference No:	251603761

Report

HEMATOLOGY

Test Name	Result	UOM	Bio. Ref. Interval
Sample Type: EDTA Whole Blood			
Hb	9.90	g/dL	11.5 - 15.5
Hematocrit	30.90	%	35 - 45
RBC count	3.22	10 ⁶ /μL	4.0 - 5.2
WBC count	3.60	10 ³ /μL	5.0 - 13.0
Platelet count	237.00	10 ³ /μL	170 - 450
MCV	96.00	fL	77 - 95
MCH	30.70	pg	25 - 33
MCHC	32.00	g/dL	31 - 37
RDW-CV	13.30	%	11.6 - 14
Neutro	48.30	%	23-53%
Lympho	37.50	%	23-53%
Eosino	4.70	%	1-4%
Mono	9.20	%	2-10%
Baso	0.30	%	0-1 %
NRBC	0	%	
Neutro - Abs	1.74	10 ³ /μL	2.0-3.0
Lympho- Abs	1.35	10 ³ /μL	1.0-5.0
Eosino - Abs	0.17	10 ³ /μL	0.1 - 1.0
Mono - Abs	0.33	10 ³ /μL	0.2 - 1.0
Baso - Abs	0.01	10 ³ /μL	0.02 - 0.1

-----End of Report-----

Dr. Sandip Kumar Datta
(MD Biochemistry)

Dr. Tushar Sehgal
(DM Hematopathology)

Dr. Suneeta Meena
(MD Microbiology)

Dr. Tushar Sehgal DM
(Hematopathology)
18-Oct-2025 16:42



अ० भा० आ० सं० अस्पताल / A.I.I.M.S. HOSPITAL
बहिरंग रोगी विभाग / Patient Department



3 IS PROHIBITED IN HOSPITAL PREMISES

बाल चिकित्सा विभाग
UHID: 108079380
ABHA: yadav_7201701@abdm
Dept No: 20250030002924

कमरा / Room C-219
Queue / संख्या F32
Unit-II, Paediatric.

OPR-6

अर्पिता यादव / ARPITA YADAV

D/O KUNJ BIHARI
8Y 9M 23D / F (महिला)
BAREILLY, PANDAV, DEORIA, UTTAR
PRADESH, INDIA
Ph: 8004561742
Follow Up Patient

General Rs 0

मंगल, शुक्र, TUE, FRI (मंगल, शुक्र)



Reporting: 08:36:56
21/10/2025

ब० र० वि० पंजीकृत सं० / O.P.D. Regn. No.

आयु
Age

पता / Address

2025-2/10/25

निदान / Diagnosis

Suprasellar Tumour (Embryonal G).

दिनांक / Date

उपचार / Treatment

9
21-10-25

- Post Craniotomy + Tumour Decompression (5/2/25)
- Completed 6 cycles of Ifos, Etop, Carboplat based chemo on 5/8/2025

→ Repeat MRI (6.5.25)

- Post op cavity in suprasellar region & no focal enhancement
- Enhancing dural thickening along @ frontal + R/L Temporal pole? Dural spread of disease.

→ Planned for RT (CSI 36 Gy in 18 fractions)
Special for Breast to tumour bed (18Gy/9f)

Dr,
Tab. Thyronorm
37.5mcg (Mon-Fri)
50mcg (Sat + Sun)

Tab. Mifinorm 1/2 h 1000
→ Stopped 1 month back.

T. Hicome 1/2 - 1/2 - 1/2



एम्स का यही संकल्प, स्वच्छता से काया कल्प / CLEAN AND GREEN AIIMS

संगठन की भावना, स्वच्छता से काया कल्प (ORGAN DONATION, A GIFT OF LIFE)





अ० भा० आ० सं० अस्पताल / A.I.I.M.S. HOSPITAL
बहिरंग रोगी विभाग / Patient Department



3 IS PROHIBITED IN HOSPITAL PREMISES

बाल चिकित्सा विभाग
UHID: 108079380
ABHA:
yadav_7201701@abdm
Dept No: 20250030002924
अर्पिता यादव / ARPITA YADAV

कमरा / Room
C-216
Queue /
संख्या F32
Unit-II, Paediatric.

OPR-6

D/O KUNJ BIHARI
8Y 9M 20D / F (महिला)
BAREILLY, PANDAV, DEORIA, UTTAR
PRADESH, INDIA
Ph: 8004561742
Follow Up Patient

मंगल, शुक्र, TUE, FRI (मंगल, शुक्र)



Reporting: 08:36:55
21/10/2025

ब० र० वि० पंजीकृत सं० / O.P.D. Regn. No.

आयु
Age

पता / Address

1003-2/10/25

निदान / Diagnosis

Suprasellar Tumour (Embryonal Ca).

दिनांक / Date

उपचार / Treatment

- Post Craniotomy + Tumour Decompression (5/2/25)
- Completed 6 cycles of Ifos, Etop, Carboplat based chemo on 5/8/2025

→ Repeat MRI (6.9.25)

- Post op cavity in suprasellar region & no focal enhancement
- Enhancing dural thickening along frontal + b/l Temporal pole? Dural spread of disease.

→ Planned for RT (CSI 36 Gy in 18 fractions)
→ Boost to tumour bed (18 Gy/9 fractions)

Dr,
Tab. Thyronorm
37.5mcg (Mon-Fri)
50mcg (Sat + Sun).

Tab. Mifinon 1/2 4000
→ Stopped 1 month back.

T. Hicore 1/2 - 1/2 - 1/2



एम्स का यही संकल्प, स्वच्छता से काया कल्प / CLEAN AND GREEN AIIMS



18/10/2022

Na 146 mmol
T₄ 8.5 µg/dL.
FT₄ 0.9 ng/dL.

usually off Minitrin for
1 1/2 months → have not
need to wake up at night
to void

Adv

- ① T. Thyronorm 37.5mg 80 Mon-Thurs
50mg on Fri-Sun
- ② T. Hicore 5mg 1/2 — 1/2 — 1/2
- ③ In case of polyuria to rectify
serum sodium + 1/10
- ④ few in 6 wks to Na
- T₄, free T₄.
- 1/10 charting

Dr. PRADEEP CHANDRA
DM Senior Resident
Department of Pediatrics
AIIMS, New Delhi



ABHA:

yadav 7201701@abdm

Dept No: 20250030002924

अर्पिता यादव / ARPITA YADAV

D/O KUNJ BIHARI
8Y 9M 3D / F/(महिला)

BAREPAR, PANDAV, DEORIA, UTTAR
PRADESH, INDIA

Ph: 8004561742 General Rs 0

Follow Up Patient

C 216

Queue /
संख्या

F49

Unit-III, Paediatric.

बुध, शनि, Wed, Sat



Reporting: 08:19:44
04/10/2025

LH18102500018 108079380
 LC1810250153 108079380
 ARPITAYADAV

(N/O) on 8/10/25
CS4 KF-1 (5-1)

1
Quinta
da

14/10/25



UHFID: 108079380

Dept No: 20250030002924

अर्पिता यादव / ARPITA YADAV

D/O FULNJI BIHAR
8Y 9M 7D / F (महिला)

BARBAR, PANDAV DEORIA, UTTAR
PRADESH, INDIA

Ph: 800 456 1742 General Rs. 0
Follow Up Patient

कमरा / Room

C 216

Queue /
संख्या

F62

Unit-III Paediatric

बुध, शनि, Wkd, Sat



Reporting: 08 52:40
08/10/2025

Bil eura che x 2 d
 r cor y z c $\oplus$

Advise Elid ciplox 20 ~~30~~ 30
- 4 day
- 4 day
consultation
opinion

Adv

~~14~~ CETIRIZINE (5mg/5ml) 5ml

N/v 25/10/21

718
CBC / 2 ft 8 ft
thyroid profile

DR. NIKITA JAKHAR
Senior Resident
Paediatric Oncology
Deptt. of Paediatrics
Institute of Medical Sciences
All India
New Delhi- 110029

Dr. REMA KURADE
Senior Lecturer

ब० रो० वि० कार्ड
O.P.D. Card



नेत्र अमृत उपहार है
जो आप ही दे सकते हैं

अनुभाग व दिन
Section and Day VI
बुधवार व शनिवार
Wednesday & Saturday

कमरा नंबर
Cabin No.

डा० गजेन्द्र प्रसाद नेत्र विज्ञान केन्द्र
अ - दिल्ली - 110029

UHID: 108079380
ABHA:
Dept No. 20250050013626
अर्पिता यादव / ARPITA YADAV

D/O KUNJ BIHARI
8Y 7M 18D / F
BAREPAR PANDAV DEOR A LTTAR
PRADESH INDIA
Mob: 8004561742
Follow Up Patient General Rs 0

संख्या / Queue 10
कमरा / Room: 32
Unit-VI
RPC OPD

Dr Bhavna Chawla

VED, SAT
बुध शनि
Registration time
20/08/2025 09:40:31 AM

एकक
Lesh's Unit

आयु
Age

पता
Address

दिनांक DATE	निदान DIAGNOSIS	उपचार Treatment
12 D AUG 2025	VA - transparency transparency done	
VA - 6/6	IOP - 12	
OK done		

old Refractive
Lenses
exam Completed
Elo Cipro x
on lid
on Saturday

सहायक प्रचार्य नेत्र विज्ञान
Asst. Professor of Ophthalmology
डा० गजेन्द्र प्रसाद नेत्र विज्ञान केन्द्र
Dr. R. G. Prasad Ophthalmic Sciences
New Delhi-28

कृपया इस कार्ड को सुरक्षित रखें तथा अस्पताल में दिखाने के लिए साथ लायें।

Kindly keep this Card safely and bring it on your follow-up visits.

- धूम्रपान निषेध 1. No Smoking
- कूड़ा कर्कट केवल कूड़ेदान में ही डालें 2. Use Dustbin
- थूकिये नहीं 3. No Spitting

ब० रो० वि० कार्ड
O.P.D. Card

डा० राजेन्द्र प्रसाद नेत्र विज्ञान केन्द्र



नेत्र अमृत्य उपहार है
जो आप ही दे सकते हैं

अनुभाग व दिन
Section and Day **VI**
बुधवार व शनिवार
Wednesday & Saturday

कमरा नंबर
Cabin No.



UHID: 108079380

ABHA:

Dept No: 20250050013626

संख्या / Queue 18

कमरा / Room: 32

Unit-VI
RPC OPD

अर्पिता यादव / ARPITA YADAV

Dr Bhavna Chawla

D/O KUNJ BIHARI
8Y 8M 12D / F

BAREILLY, PANDUA, DEORIA, UTTAR

PRADESH, INDIA

Mob: 8004561742

General Rs. 0

Follow Up Patient

WED, SAT
बुध, शनि



Registration time:

13/09/2025 10:59 37 AM

का एकक

nkatesh's Unit

आयु
Age

पता
Address

दिनांक
DATE

निदान
DIAGNOSIS

13 SEP 2025

उपचार Treatment

① slit point test. tarsorrhaphy.
Tan ih
H
war com. follow
② 9 (mccar) व 10 (mccar) लिक्विड
10 (mccar) H

Dr. R.P. Chawla
Dr. S. D. K. RAO
Senior Resident
Dr. R.P. Chawla
Dr. S. D. K. RAO
Senior Resident
Dr. R.P. Chawla
Dr. S. D. K. RAO
Senior Resident

कृपया इस कार्ड को सुरक्षित रखें तथा अस्पताल में दिखाने के समय हर वक्त साथ लायें।

Kindly keep this Card safely and bring it on your follow-up visits.

- धूम्रपान निषेध
- कूड़ा कर्कट केवल कूड़ेदान में ही डालें
- थूकिये नहीं
1. No Smoking
2. Use Dustbin
3. No Spitting

डॉ. राजेन्द्र प्रसाद नेत्र विज्ञान केन्द्र
Dr. Rajendra Prasad Centre for Ophthalmic Sciences
अ.भा.आ.स. / A.I.I.M.S.

अंसारी नगर, नई दिल्ली-110029 / Ansari Nagar, New Delhi - 110029

अल्पअवधि हेतु भर्ती कार्ड (लघु प्रक्रियाएं/ई.यू.ए.)

SHORT ADMISSION CARD (SHORT PROCEDURES /EUA)

छुट्टी की पर्ची / DISCHARGE SLIP

दिनांक / Date

यू.एच.आई.डी. सं.

UHID No

नाम / Name

खंड / Section.....

Short Admission No.

निदान / Diagnosis :

दाएँ / (R) :

बाएँ / (L) :

विशिष्ट जाँचे / Special Investigations :

DR. RAJENDRA PRASAD CENTRE FOR OPHTHALMIC SCIENCES		
UHID: 108079380	Date: 01/07/2025 08:21:22 AM	
CR	Ward Name: RPC OT	Bed No:
No.: R-027388-25		Temporary
Name: MISS.		Bed
ARPITA YADAV	Unit In-charge: Dr. Pradeep Venkatesh	
Age 8 Y 6 M 0 D /	Unit-VI	
F		
	ACCOUNTS-21-21186/202526	RS. 60
D/O KUN BIHARI		
Address BAREPAR, PANDAVDEORIA, UTTAR PRADESH		
		

शल्य चिकित्सा / Surgery :

उपचार / Treatment :

नाम व हस्ताक्षर
Name & Signature
(DOCTOR)

निरंतरता / Follow-up :

सलाह / Advice :

1. अपनी आँखों को न मले। धूप के चश्मे का प्रयोग करें।
Do not rub your eyes. Use goggles in sunlight
2. दो सप्ताह तक भारी वजन उठाने से बचें।
Refrain from lifting heavy weights.

2. चिकित्सक के निर्देशानुसार नियमित रूप से दवाईयाँ लेते रहें।
Put medicines regularly as prescribed.
4. कृपया उपर्युक्त निर्धारित समय पर अपने चिकित्सक से अवश्य मिलें।
Please meet your doctor as and when prescribed above.

कृपया इस कार्ड को सुरक्षित रखें तथा अस्पताल में दिखाने के समय हर वक्त साथ लायें।